

PROGRESS REPORT

INVESTIGATION OF PEROGNATHUS AS AN EXPERIMENTAL ORGANISM
FOR RESEARCH IN SPACE BIOLOGY

1 April through 30 June 1966

GPO PRICE \$ _____
CFSTI PRICE(S) \$ _____
Hard copy (HC) \$1.00
Microfiche (MF) .50

653 July 65

R. G. Lindberg, Ph.D.
Principal Investigator

PREPARED UNDER CONTRACT NASw-812

for

OFFICE OF SPACE SCIENCES
NATIONAL AERONAUTICS AND SPACE ADMINISTRATION
WASHINGTON, D. C. 20546

NORTHROP SPACE LABORATORIES
3401 WEST BROADWAY
HAWTHORNE, CALIFORNIA 90250

N66 34072
(ACCESSION NUMBER)
18
(PAGES)
CR-77100
(NASA CR OR TMX OR AD NUMBER)


(THRU)
1
(CODE)
04
(CATEGORY)

FACILITY FORM 602

Investigation of Perognathus as an
Experimental Organism for Research in
Space Biology (Contract NASw-812)

1 April through 30 June 1966

R. G. Lindberg, Ph.D.
Principal Investigator


George H. Sullivan, M.D.
Director, Life Sciences

Northrop Space Laboratories
3401 West Broadway
Hawthorne, California 90250

ANATOMY OF THE BRAIN OF PEROGNATHUS LONGIMEMBRIS

Kyllikki Grubel

I. INTRODUCTION

When an animal enters hibernation, certain changes take place in its body functions. The body temperature decreases from normothermic levels, $\sim 37^{\circ}\text{C}$, down to $0-2^{\circ}\text{C}$ above the ambient temperature. Oxygen consumption and basal metabolic rate decline. Heat production disappears. Heart rate and respiratory rate decrease. The order in which these things can be observed to take place varies somewhat from species to species, but body temperatures appear to be subservient to the changes in respiration, heart rate or oxygen consumption (Hoffman, 1964). These phenomena are, however, only a result, not the cause, of entry into hibernation. Entry into hibernation is not a simple passive abandonment of temperature regulation, but rather thermoregulatory mechanisms become readjusted at this time. It has been suggested that these changes can be mediated only via the autonomic nervous system. Certain biochemical adjustments or a process of acclimatization takes place in the central nervous system of the prepared hibernator.

As hibernation ensues, certain specific structures or pathways are stimulated to regulate and coordinate the physiological changes as temperatures drop. Throughout hibernation, the peripheral nervous system appears to have an increased sensitivity to certain stimuli. During this period, certain subcortical areas remain functional, ensuring regulation of temperature and of cardiac and respiratory function, while the higher centers become reduced in activity but may maintain a certain minimal function (Hoffman, 1964). The temperature regulation is governed primarily by the thermodetectors of the hypothalamus, and it is possible that some biochemical changes take place in this area of the brain prior to the entry into hibernation. These speculative biochemical changes in the hypothalamus may be the triggering factor for entry into hibernation.

Much more factual information is available on the arousal phase of hibernation than on the entry phase. As arousal commences, the thoracic and brown fat temperature, heart rate, respiratory rate and cardiac output increase rapidly. Peripheral vasoconstriction restricts the increased blood flow mostly to the heart muscle, brown fat, and respiratory muscles and possibly the brain (Bullard and Funkhouser, 1962). The thermogenic brown fat tissue rewarms the blood circulating through it (Smith and Roberts, 1964), and thus aids in the rapid rewarming of heart, brain and respiratory muscles. The important role of brown fat in arousal of hibernators was shown by Smith and Hock in marmots (1963) and Smalley and Dryer in bats (1963). It appears, though, that the activation of brown fat tissue is under nervous control (Kauppinen, Bullard and Smith, 1964), and that the thermoregulatory centers of hypothalamus trigger the spontaneous arousals. It is most likely that some biochemical changes take place in the hypothalamus during hibernation and that these changes would cause the initiation of arousal.

This report describes the anatomy of the brain of P. longimembris. The task was undertaken to provide orientation in the internal structures of the brain and to establish the feasibility of studying the neurological basis of entry into and arousal from hibernation using P. longimembris as an experimental animal.

II. MATERIALS AND METHODS

Four adult mice of species Perognathus longimembris were lightly anesthetized with ether and then killed by decapitation. The brains of the animals were extirpated, cut crosswise in two parts and placed in toluidine blue fixative and stain (Davenport, 1960). After about one week's fixation period, the brains were frozen and sectioned in 50 μ thick slices. From the four sectioned brains, the best slides were chosen to compose one representative brain of P. longimembris. From this representative brain, photographs were taken from sections at 1 mm intervals. The location of each section in question is marked as a vertical line in the drawing of a medial sagittal section of a brain (fig. 1). The scale of Figure 1 is 15:1, and the scale of the cross section photographs and line drawings (figs. 2-8) is 28:1.

The small size of the pocket mouse precluded the use of standard stereotaxic apparatus to establish coordinates. The anatomical structures of the brain were identified, and the nomenclature used is that found in König and Klippel (1963).

III. RESULTS

The results are presented in the following seven photographs and corresponding line drawings of the cross sections of the brain of P. longimembris (figs. 2-8).

LEGENDS TO THE FIGURES

Figure 1. Drawing of a medial sagittal section of the brain of P. longimembris. Scale 15:1. Vertical lines 1 - 7 mark the corresponding cross section 1 - 7, (figs. 2 - 8).

Figures 2a - 8a. Photographs of cross sections of the brain of P. longimembris. Scale 28:1.

Figures 2b - 8b. Line drawings of cross sections of the brain of P. longimembris. Scale 28:1.



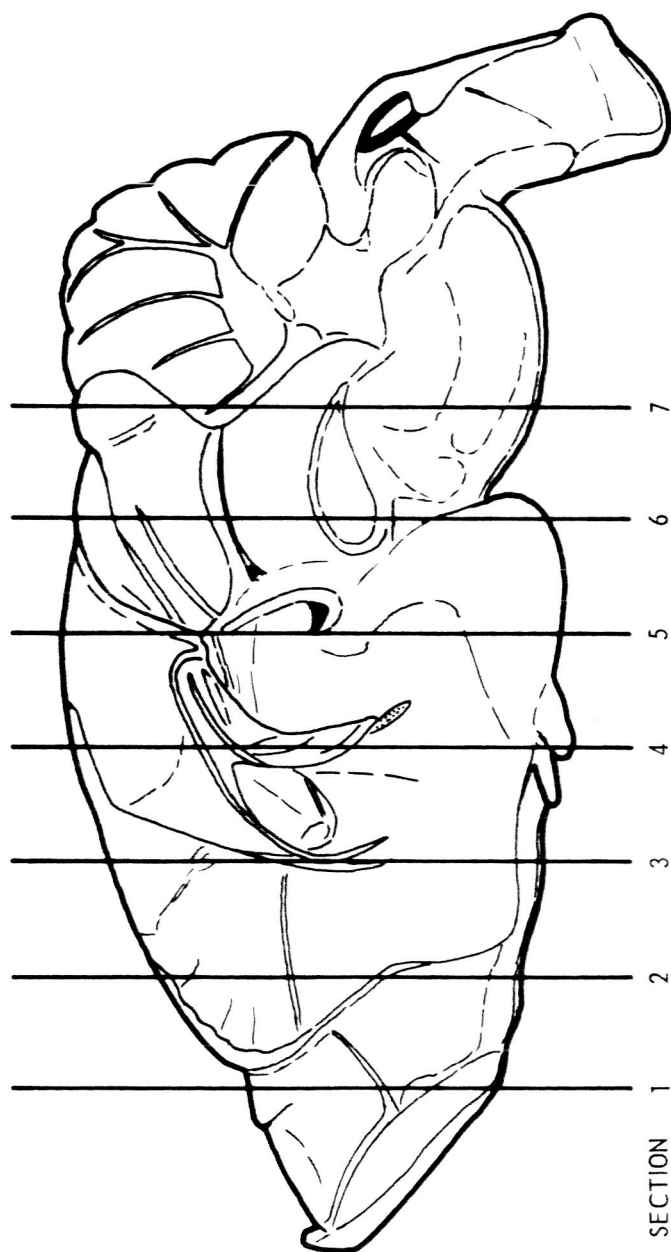

SECTION 1

2

3

4

5

6

7

1 mm

FIGURE 1



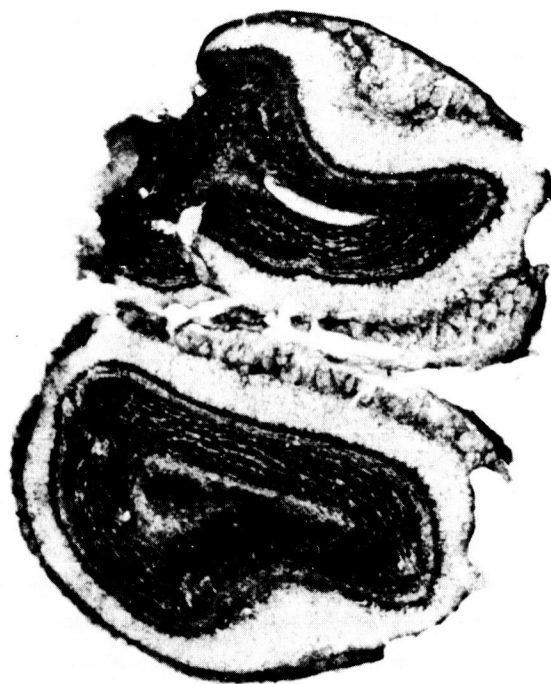

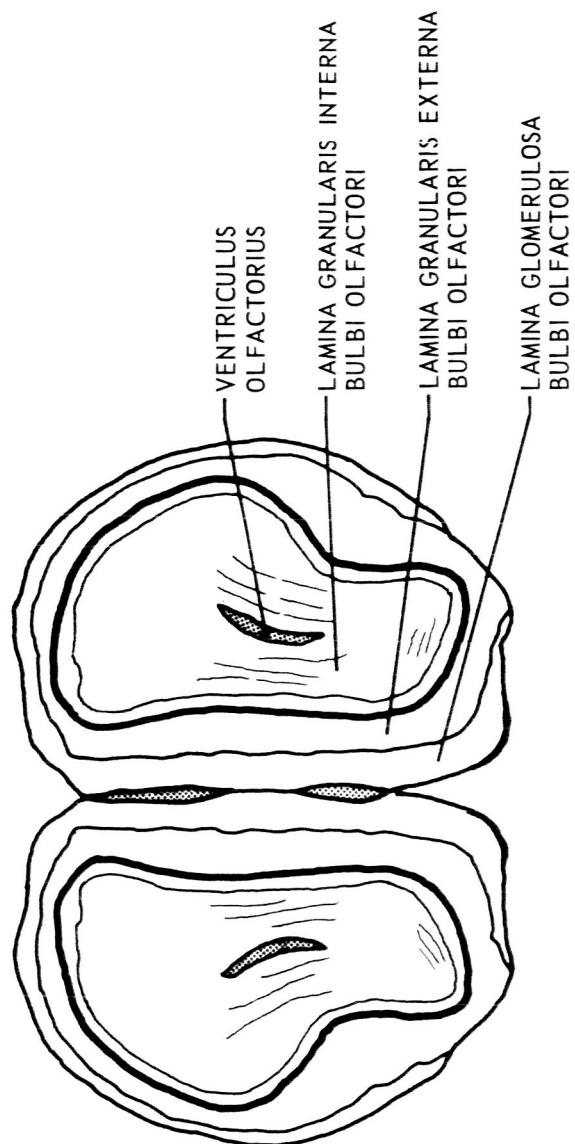

FIGURE 2



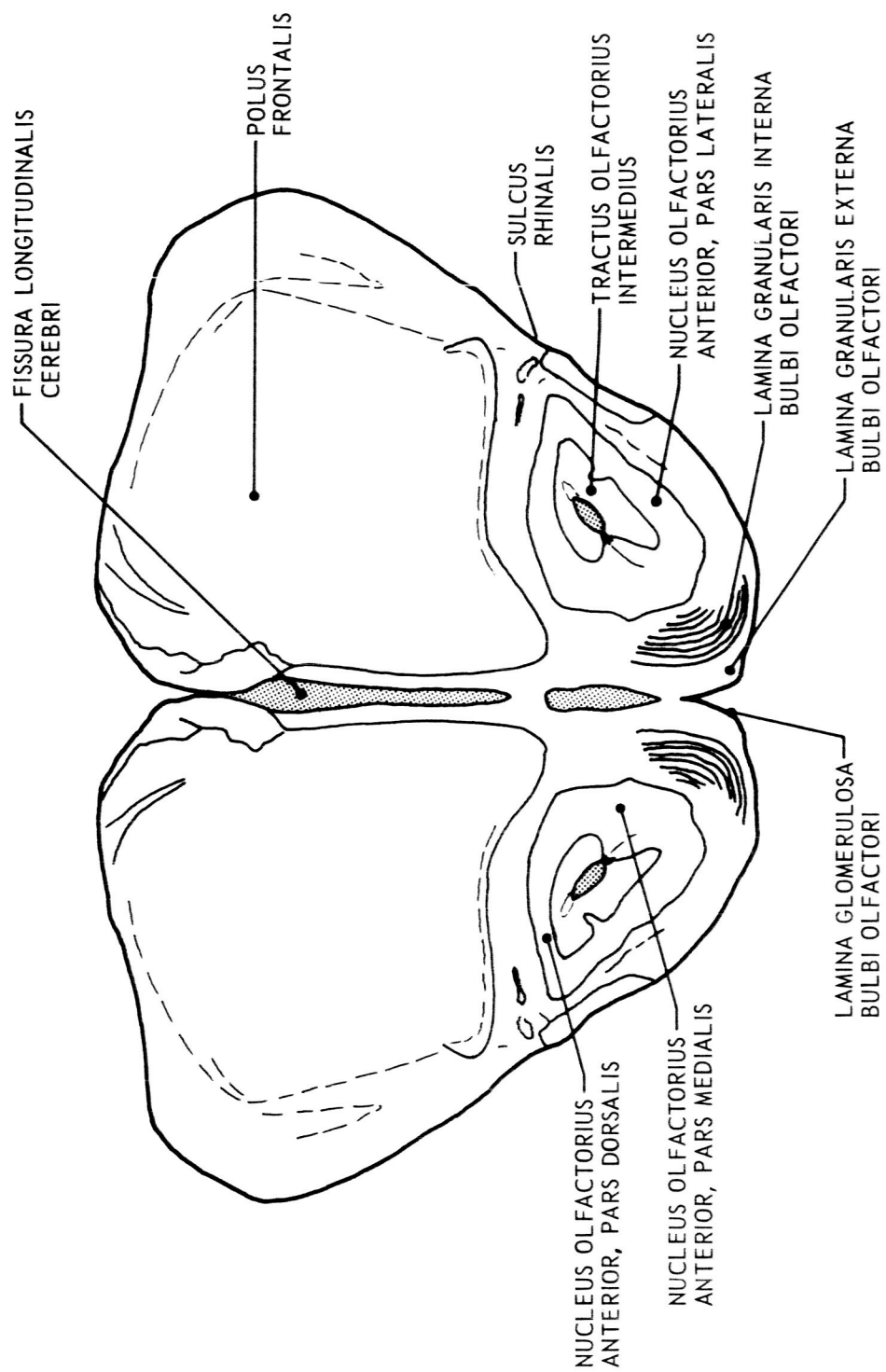

FIGURE 3



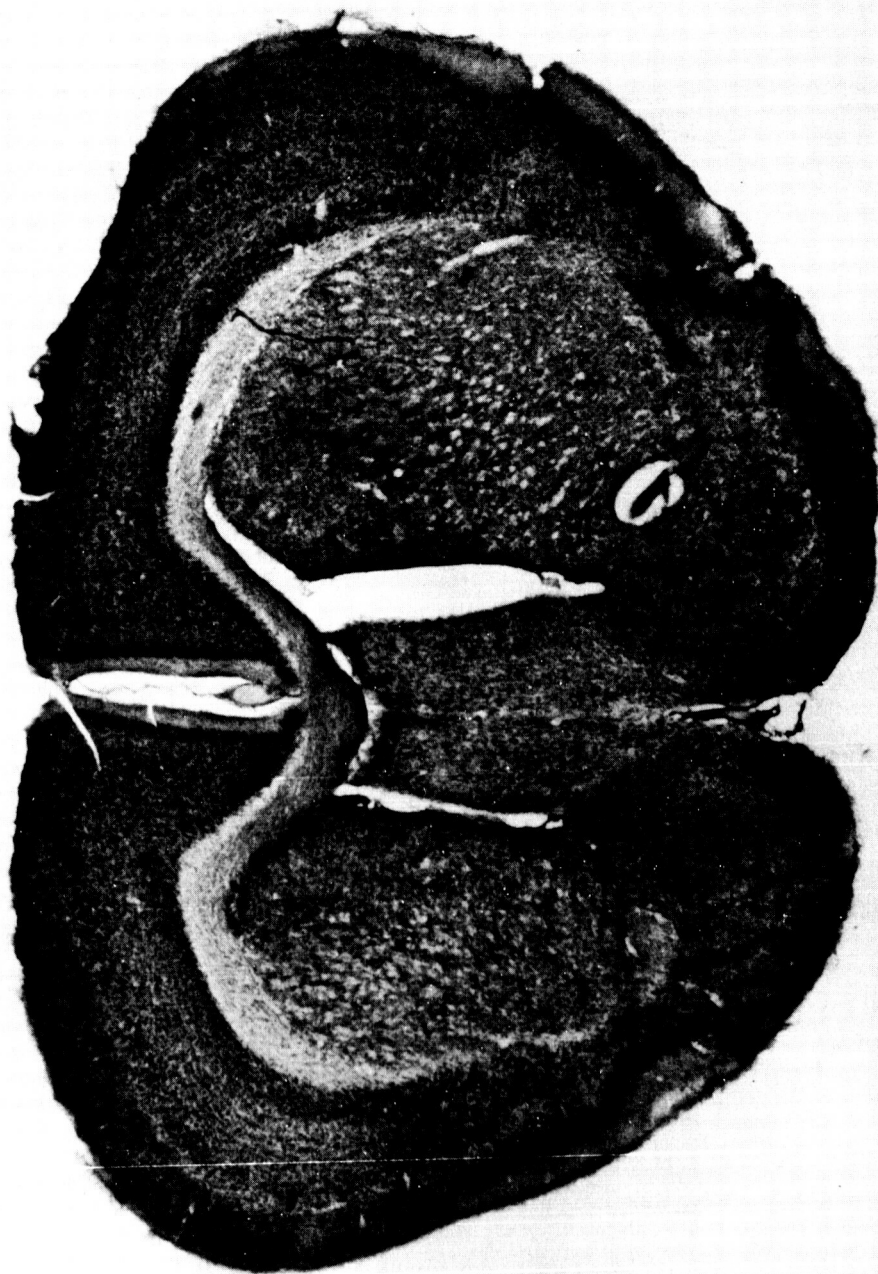

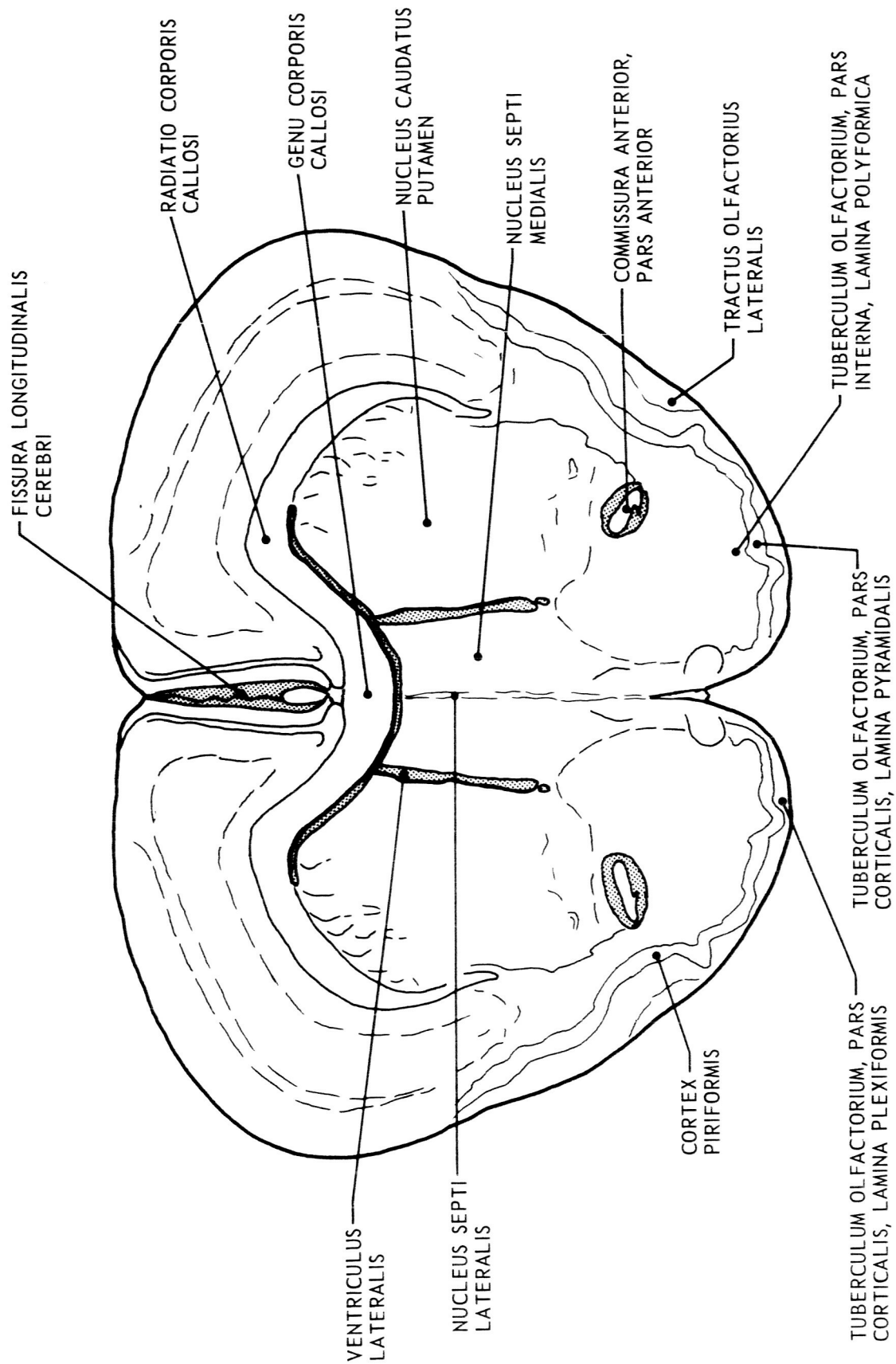

FIGURE 4



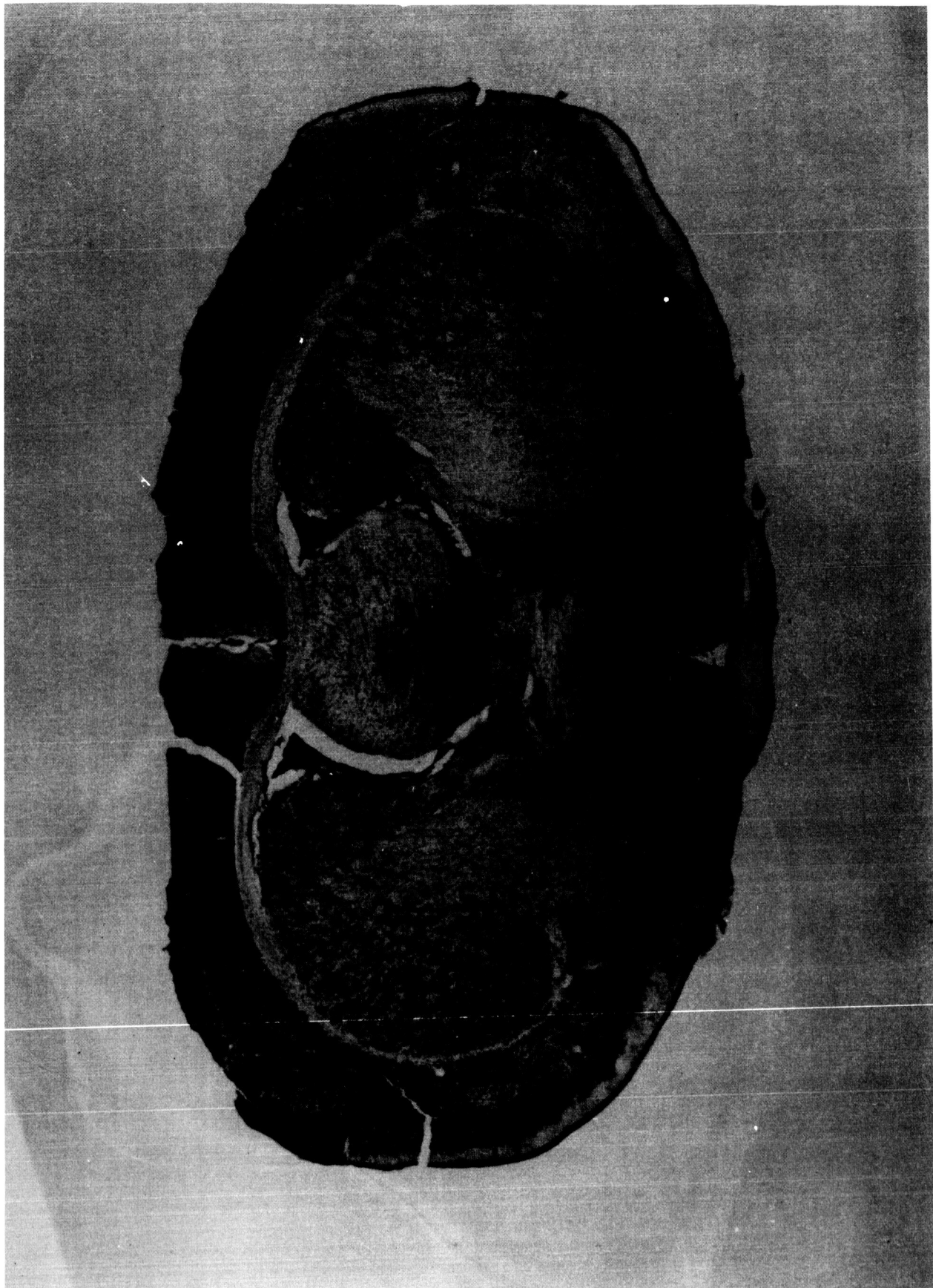

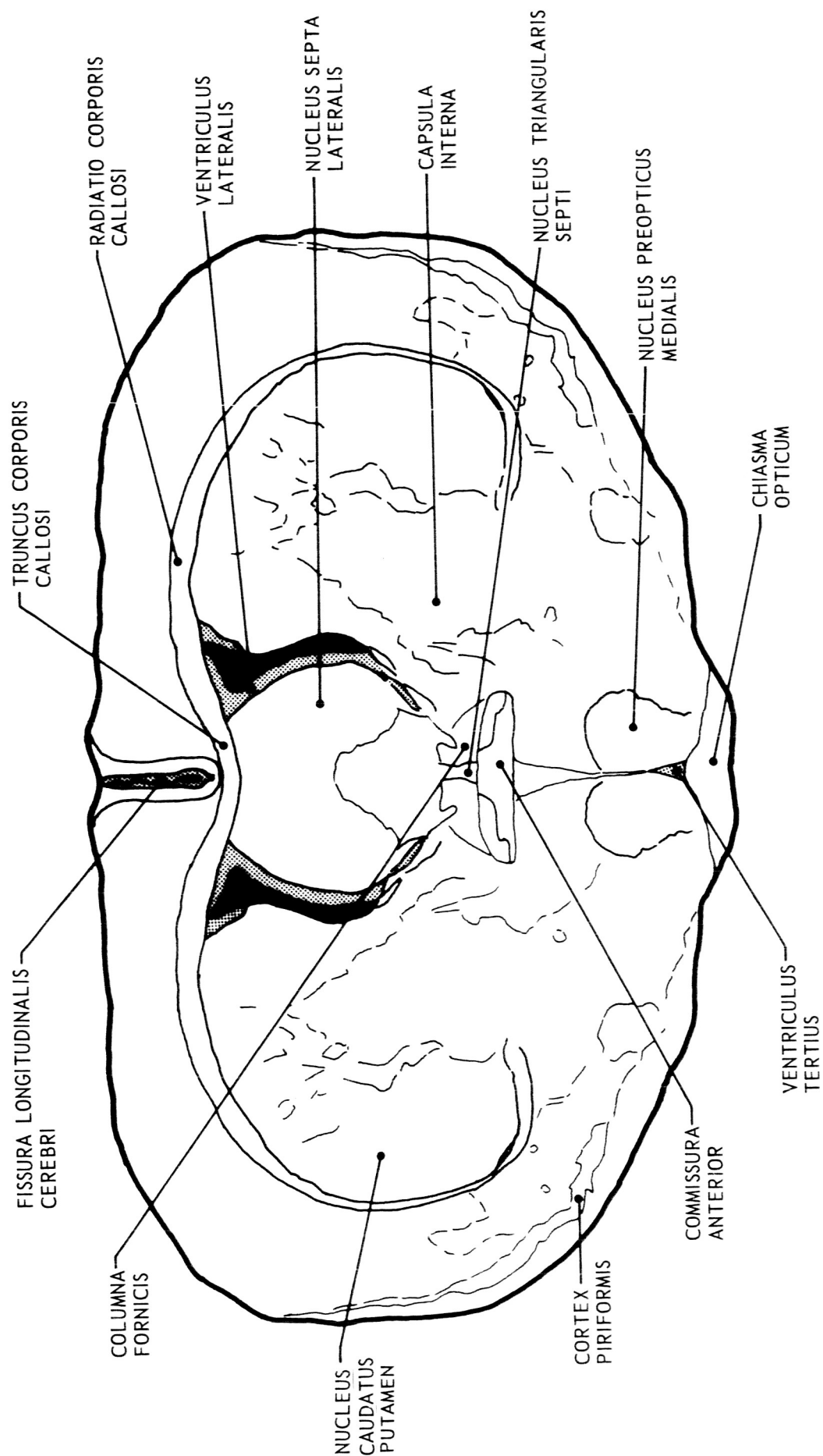

FIGURE 5



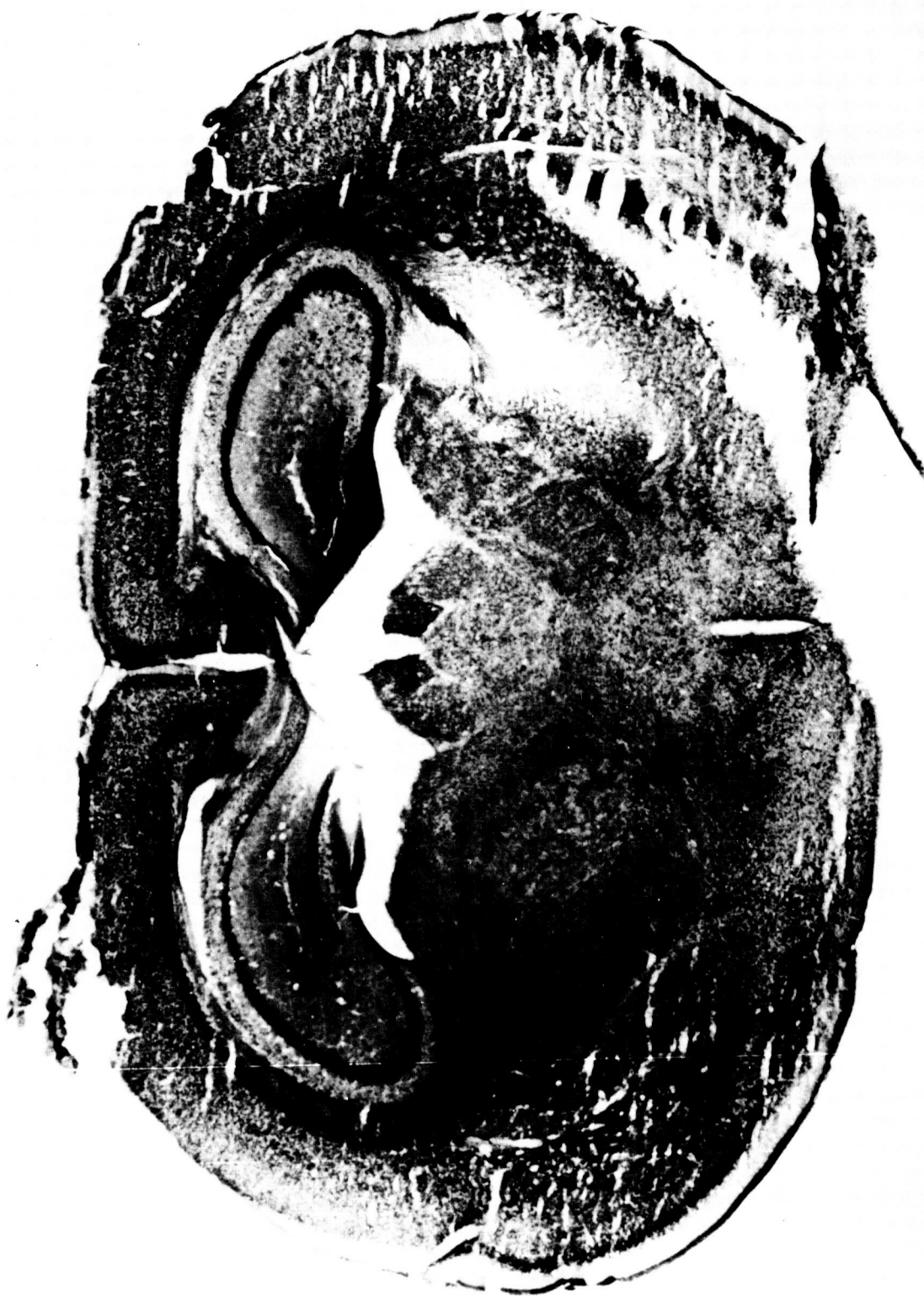

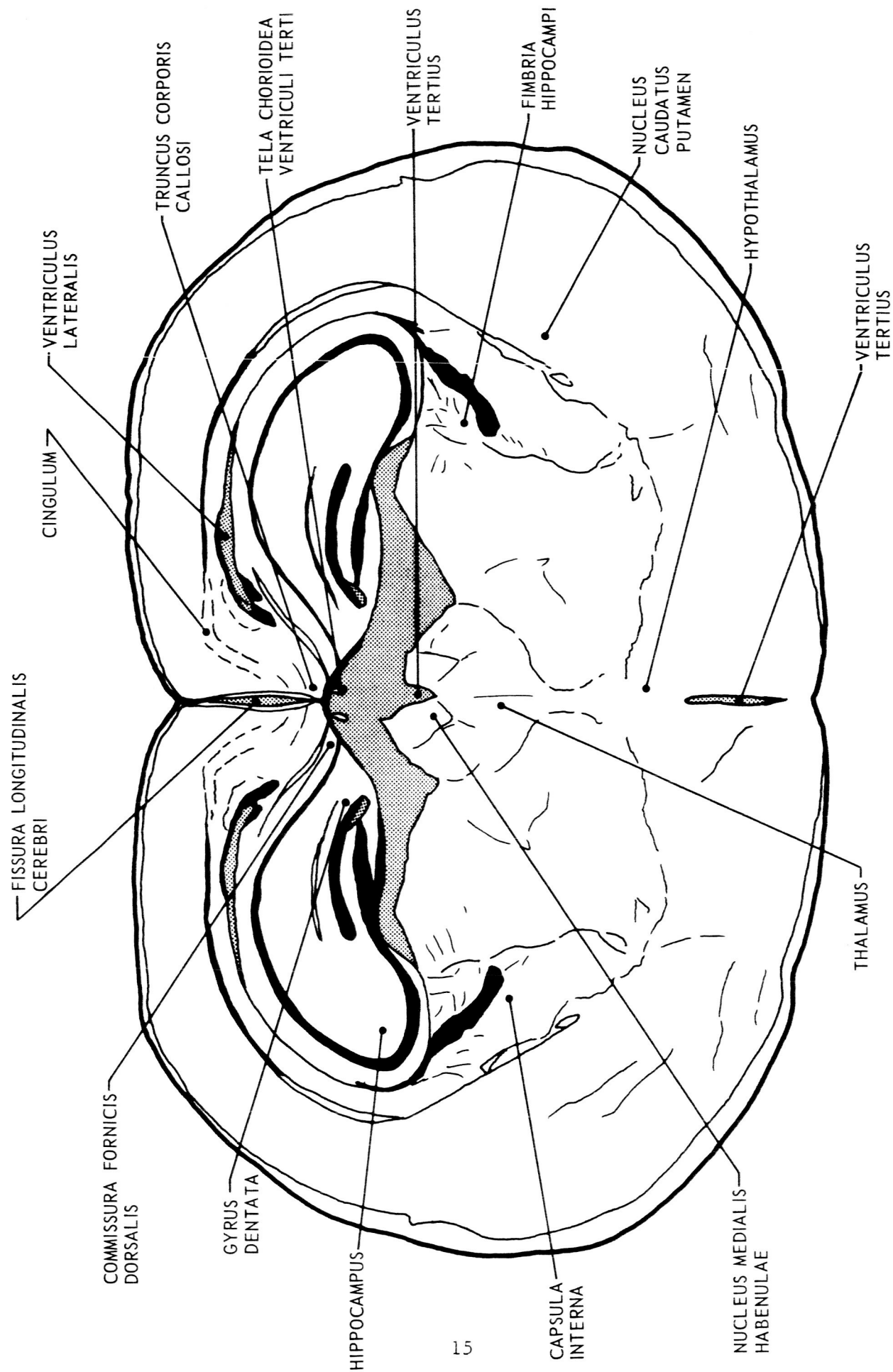

FIGURE 6



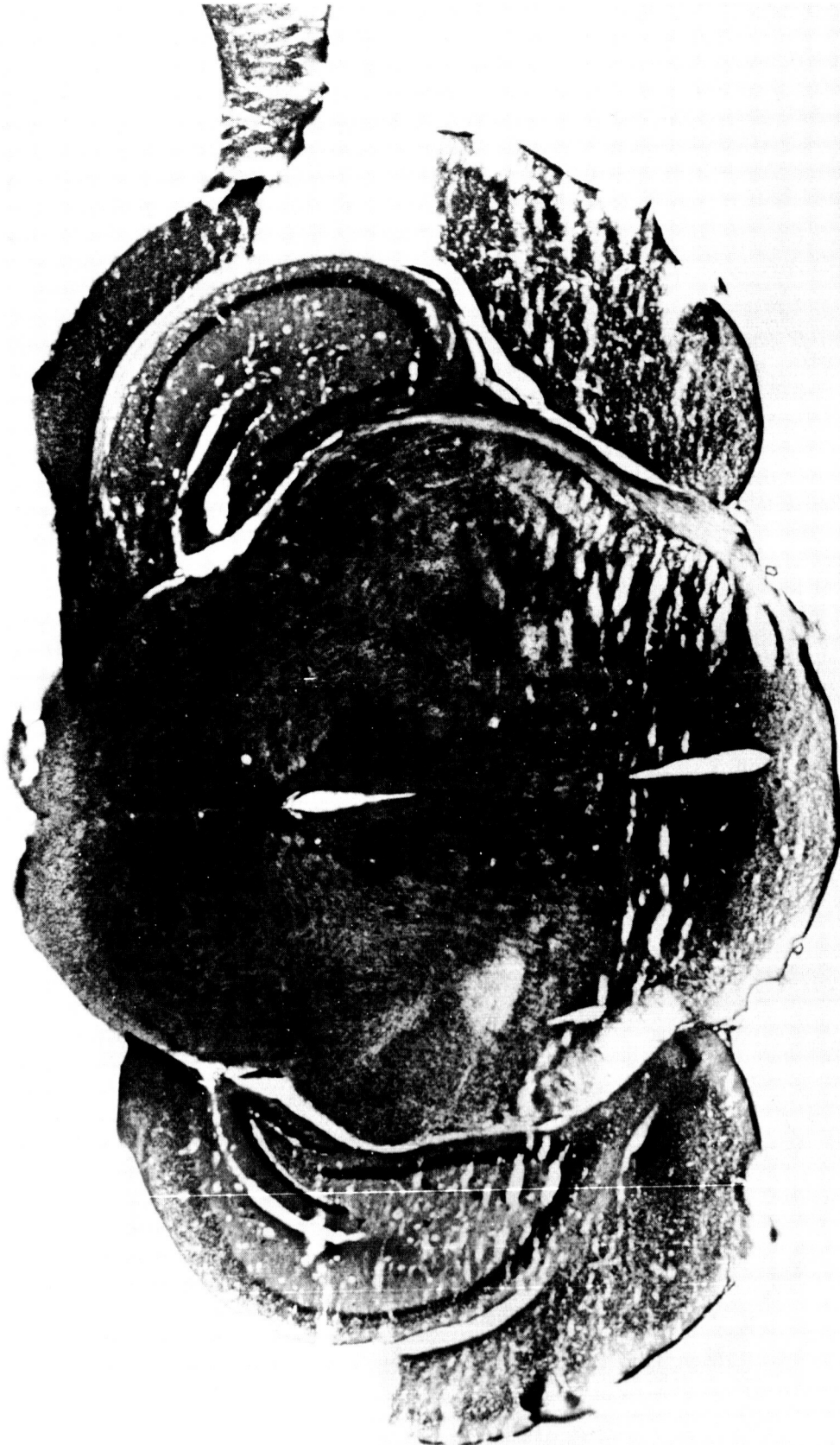

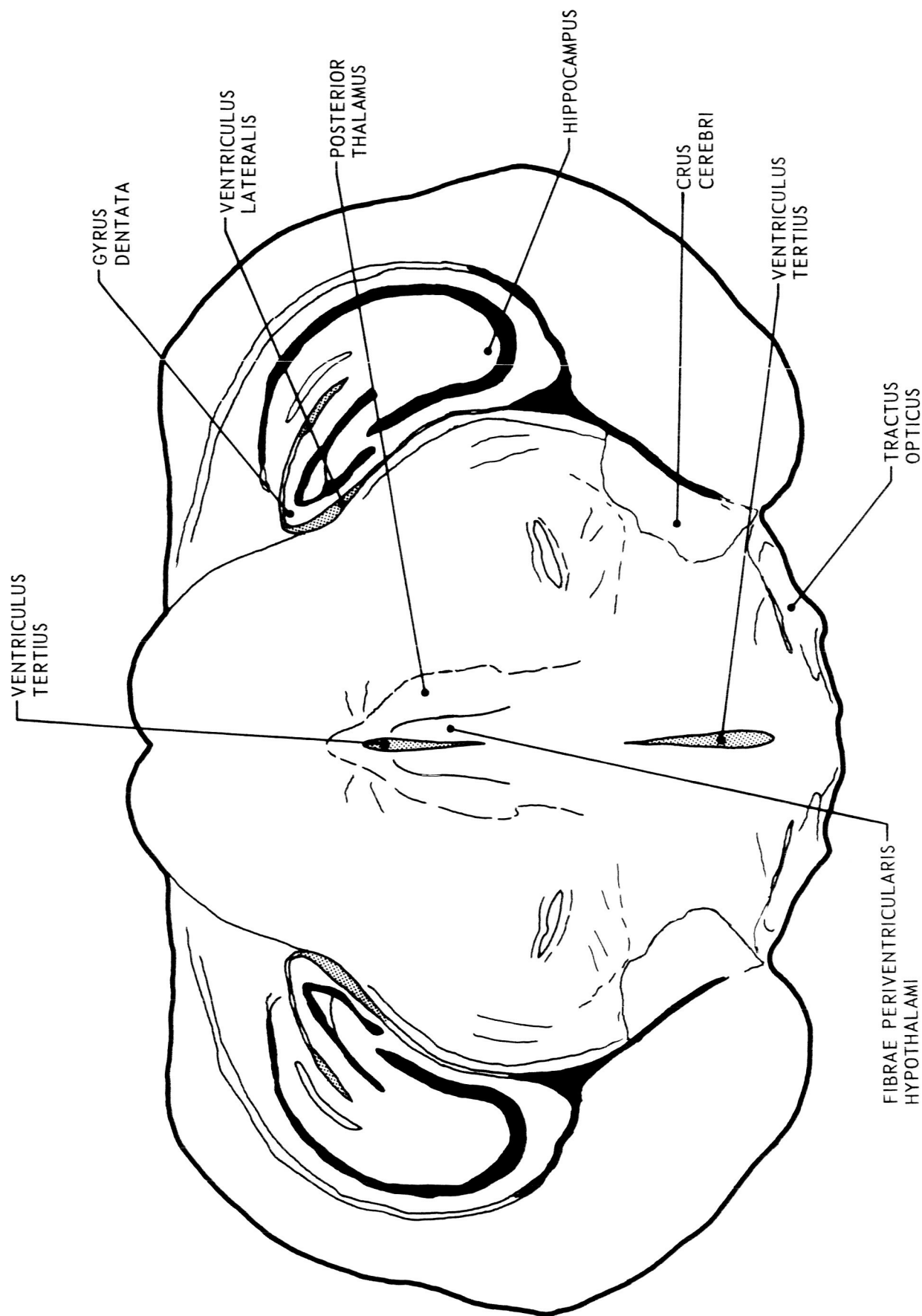

FIGURE 7



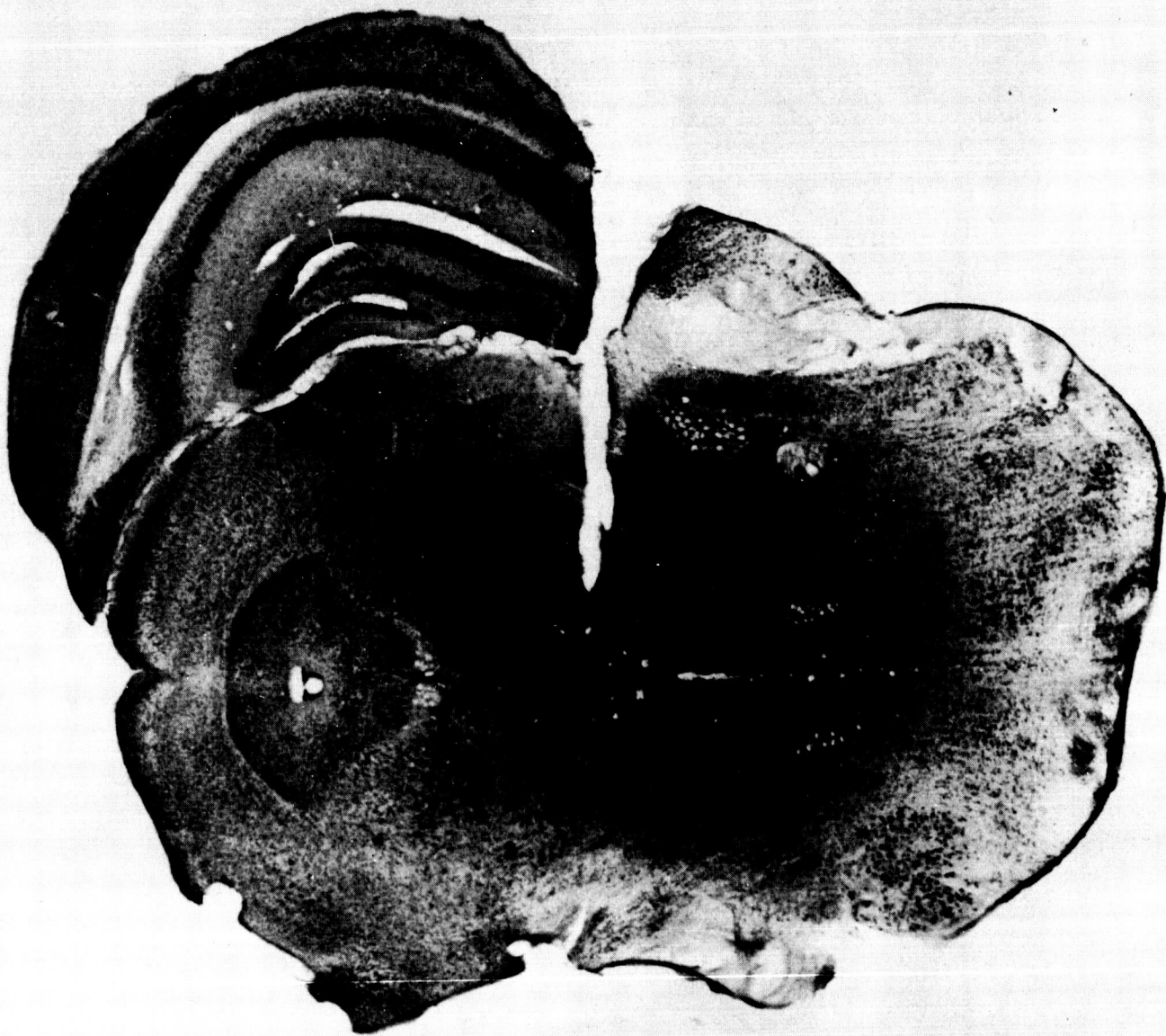

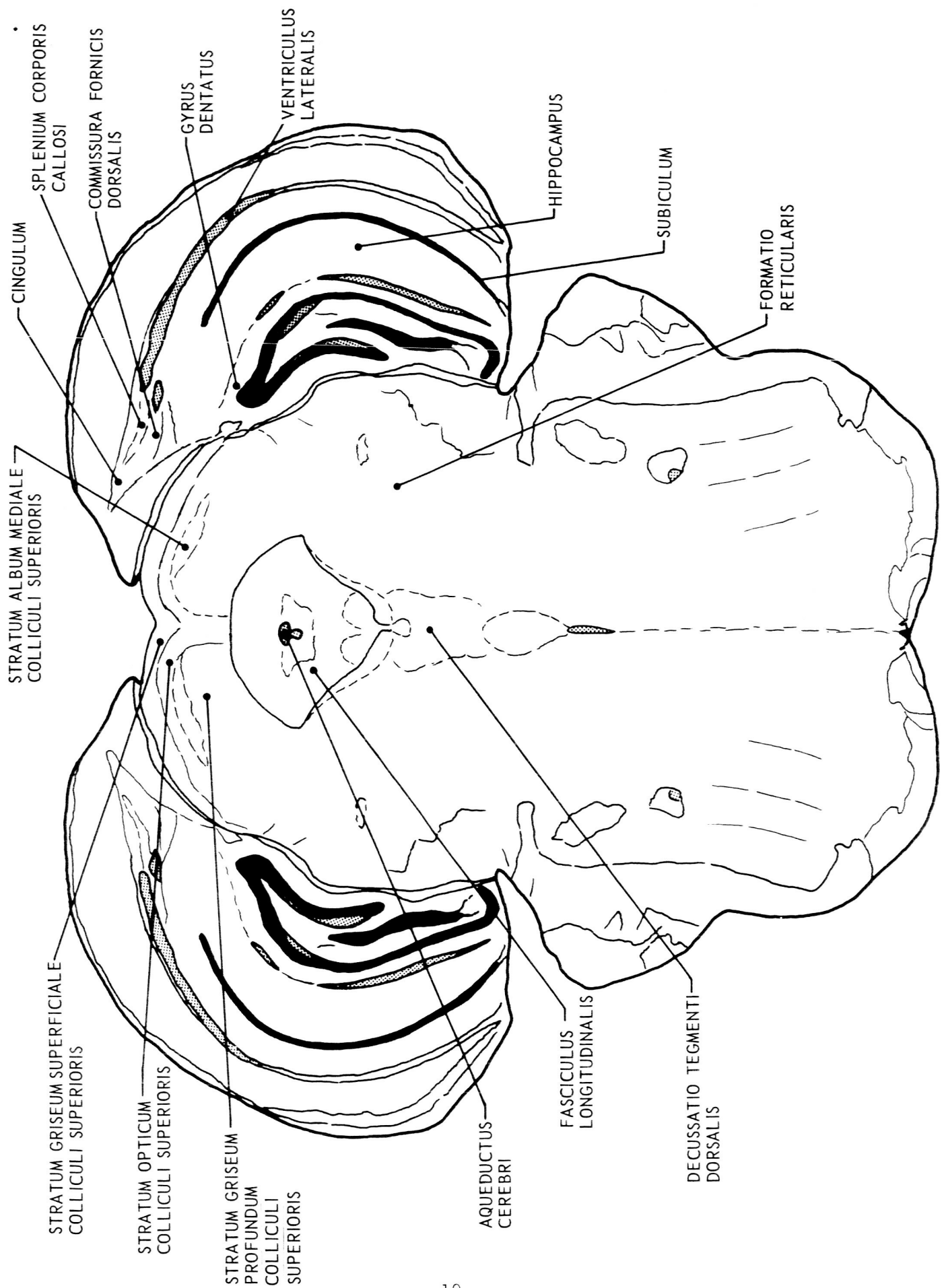

FIGURE 8

IV. SUMMARY AND CONCLUSION

The anatomy of the brain of P. longimembris does not differ markedly from that of the albino rat. However, the small size of the animal and its brain dictates the need for development of special handling techniques and equipment if the species is to be used for neurophysiological research.

REFERENCES

1. Bullard, R. W. and G. E. Funkhouser: Estimated regional blood flow by rubidium 86 distribution during arousal from hibernation. *Am. J. Physiol.* 203:266-270, 1962.
2. Davenport, H. A.: Histological and histochemical technics, W. B. Saunders Co., Philadelphia, 1960, 401 pp.
3. Hoffman, R. A.: Terrestrial animals in cold: Hibernators. In Handbook of physiology, Sec. 4, Adaptation to the environment, *Am. Physiol. Soc.*, Waverly Press Inc., Baltimore, 1964.
4. Kauppinen, K., R. W. Bullard and R. E. Smith: Tissue temperatures during arousal of hibernating ground squirrels. *Physiologist* 7(3), abstr., 1964.
5. König, J. F. R. and R. A. Klippel: The rat brain, a stereotaxic atlas..., Williams and Wilkins Co., Baltimore, 1963, 162 pp.
6. Smalley, R. L. and R. L. Dryer: Brown fat: Thermogenic effect during arousal from hibernation in the bat. *Science* 140:1333-34, 1963.
7. Smith, R. E. and R. J. Hock: Brown Fat: Thermogenic effector of arousal in hibernators. *Science* 140:199-20, 1963.
8. Smith, R. E., and J. C. Roberts: Thermogenesis of brown adipose tissue in cold-acclimated rats. *Am. J. Physiol.* 206:143-148, 1964.